SPLINTING

Dr Seyed Pouya Paknezhad,MD Assistant professor of emergency medicine



Indications for Splinting

- Fractures
- Sprains
- Joint infections
- Tenosynovitis
- Acute arthritis / gout
- Lacerations over joints
- Puncture wounds and animal bites of the hands or feet



Before starting to apply a splint

- Control pain
- Examine neurovascular condition of injured extremity and document it.
- Clean and treat wounds in injured extremity.





Splinting Equipment

Plaster of Paris

- Made from gypsum calcium sulfate dihydrate
- Exothermic reaction when wet recrystallizes (can burn patient)
- Warm water faster set, but increases risk of burns
- Fast drying 5 8 minutes to set
- Extra fast-drying 2 4 minutes to set less time to mold
- Can take up to 1 day to cure (reach maximum strength)
- Upper extremities use <u>8-10</u> layers
- Lower extremities <u>12-15</u> layers, up to 20 if big person (increased risk of burn!)



Splinting Equipment

Ready Made Splinting Material

- Plaster (OCL)
 - 10 -20 sheets of plaster with padding and cloth cover
- Fiberglass (Orthoglass)
 - Cure rapidly (20 minutes)
 - Less messy
 - Stronger, lighter, wicks moisture better
 - Less moldable



Splinting Equipment

Stockinette

- protects skin, looks nifty
- cut longer than splint
- 2,3,4,8,10,12-in. widths

Padding - Webril

- 2-3 layers, more if anticipate lots of swelling
- Extra over elbows, heels
- Be generous over bony prominences
- Always pad between digits when splinting hands/feet or when buddy taping
- Avoid wrinkles
- Do not tighten ischemia!

Ace wraps



General Principles of Splint Application

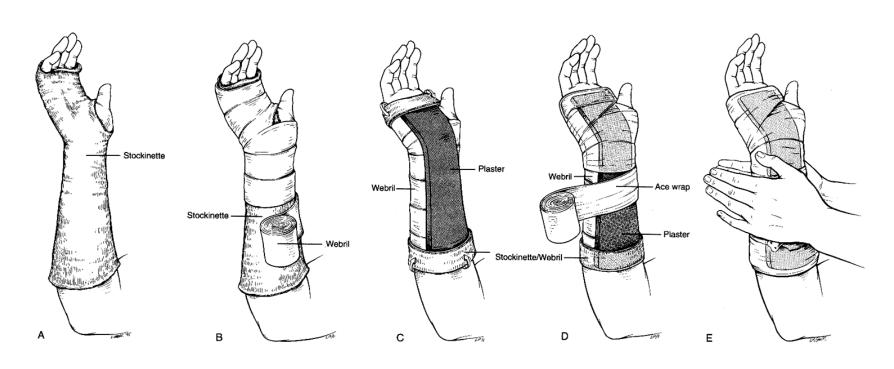

Stockinette applied to extend abt 2 -3 inches beyond plaster.

2-3 layers of Webril are applied and smoothed.

Plaster applied and stockinette rolled over plaster edge.

Ace wrap applied over as it dries. plaster.

Plaster molded



Specific Splints and Orthoses

Upper Extremity

Elbow/Forearm

- Long Arm Posterior
- Double Sugar Tong

Forearm/Wrist

- Volar Forearm / Cockup
- Sugar Tong

Hand/Fingers

- Ulnar Gutter
- Radial Gutter
- Thumb Spica
- Finger Splints

Lower Extremity

Knee

- Knee Immobilizer / Bledsoe
- Bulky Jones
- Posterior Knee Splint

Ankle

- Posterior Ankle
- Stirrup

Foot

Hard Shoe



Long Arm Posterior Splint

- Indications
 - Elbow and forearm injuries:
 - Distal humerus fx
 - Both-bone forearm fx
 - Unstable proximal radius or ulna fx (sugar-tong better)
- Doesn't completely eliminate supination / pronation -either add an anterior splint or use a double sugar-tong if complex or unstable distal forearm fx.

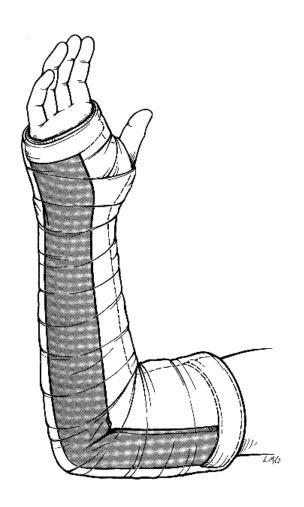



Forearm Sugar Tong

- Indications
 - Distal radius and ulnar fx.
- Prevents pronation / supination and immobilizes elbow.

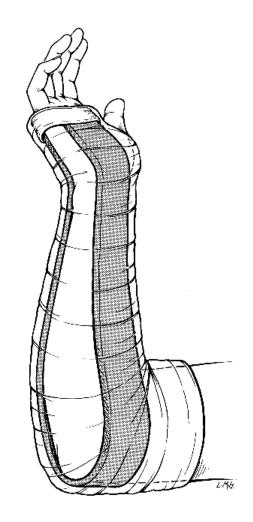



Double Sugar Tong

Indications

- Elbow and forearm fx prox/mid/distal radius and ulnar fx.
- Better for most distal forearm and elbow fx because limits flex/extension and pronation / supination.

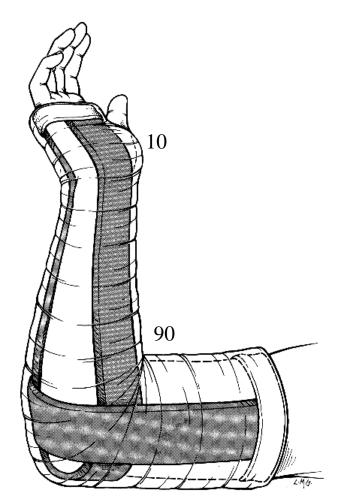



Forearm Volar Splint aka 'Cockup' Splint

Indications

- Soft tissue hand / wrist injuries - sprain, carpal tunnel night splints, etc
- Most wrist fx, 2nd -5th metacarpal fx.
- Add a dorsal splint for increased stability - 'sandwich splint' (B).
- Not used for distal radius or ulnar fx - can still supinate and pronate.

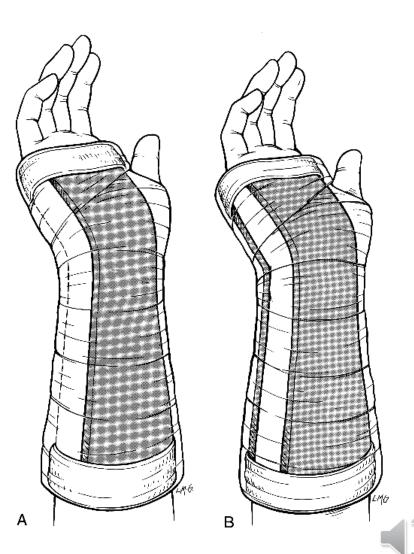

Hand Splinting

- The correct position for most hand splints is the position of function, a.k.a. the neutral position. This is with the the hand in the "beer can" position (which may have contributed to the injury in the first place): wrist slightly extended (10-25°) with fingers flexed as shown.
- When immobilizing metacarpal neck fractures, the MCP joint should be flexed to 90°.
- Have the patient hold an ace wrap (or a beer can if available) until the splint hardens.
- For thumb fx, immobilize the thumb as if holding a wine glass.

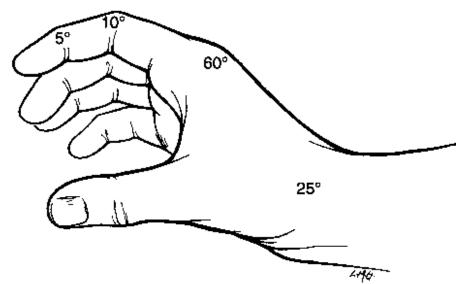



Radial and Ulnar Gutter

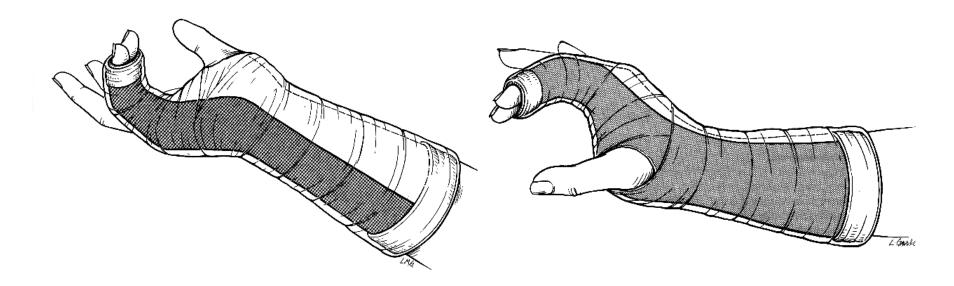

Indications

•Fractures, phalangeal and metacarpal, and soft tissue injuries of the little and ring fingers.

Indications

•Fractures, phalangeal and metacarpal, and soft tissue injuries of index and long fingers.



Thumb Spica

- Indications
 - Navicular fx seen or suspected (check snuffbox tenderness)
 - Lunate fx, lunate or perilunate disl'n.
 - All thumb fx.
 - De Quervain tenosynovitis.
- Notching the plaster (shown)
 prevents buckling when wrapping
 around thumb.

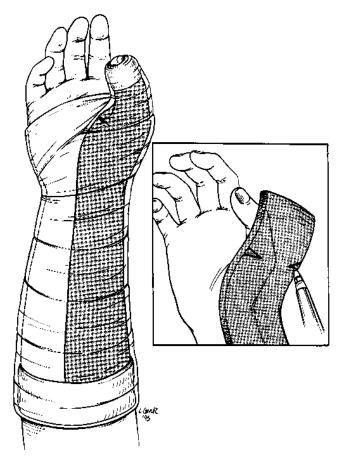



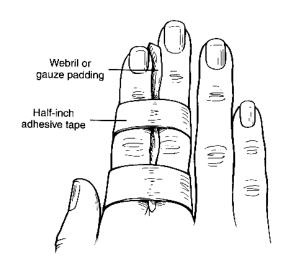

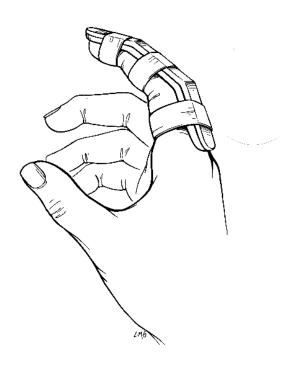

Finger Splints

- Sprains dynamic splinting (buddy taping).
- Dorsal/Volar finger splints - phalangeal fx, though gutter splints probably better for proximal fxs.



Jones Compression Dressing - aka Bulky Jones

- Indications
 - Short term immobilization of soft tissue and ligamentous injuries to the knee or calf.
- Allows slight flexion and extension - may add posterior knee splint to further immobilize the knee.

Procedure

- Stockinette and Webril.
- 1-2 layers of thick cotton padding.
- 6 inch ace wrap.





Posterior Long Leg Splint

- Indications:
- Femur Fx
- - Knee injuries
- - Mid/proximal tibial/ fibular Fx
- Use at least 16-18 layers of plaster.
- Flex knee to 10 degrees.

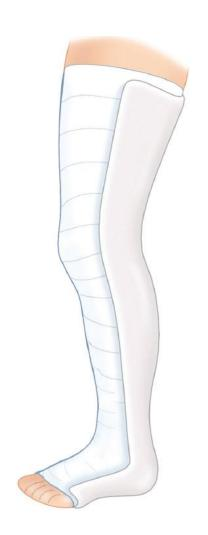



Posterior Ankle Splint

- Indications
 - Distal tibia/fibula fx.
 - Reduced dislocations
 - Severe sprains
 - Tarsal / metatarsal fx
- Use at least 12-15 layers of plaster.
- Adding a coaptation splint (stirrup)
 to the posterior splint eliminates
 inversion / eversion especially
 useful for unstable fx and sprains.

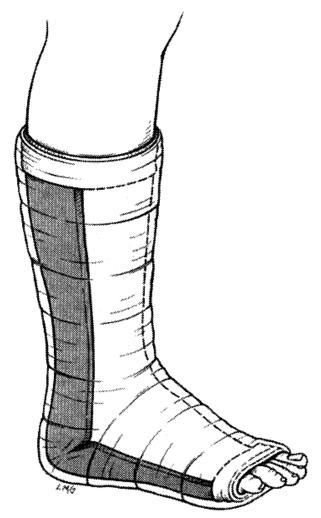



Stirrup Splint

Indications

- Similiar to posterior splint.
- Less inversion /eversion and actually less plantar flexion compared to posterior splint.
- Great for ankle sprains.
- 12-15 layers of 4-6 inch plaster.

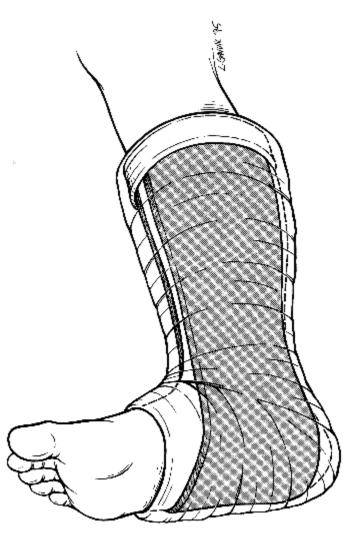



Complications

Burns

- Thermal injury as plaster dries
- Hot water, Increased number of layers, extra fast-drying, poor padding - all increase risk
- If significant pain remove splint to cool

Ischemia

- Reduced risk compared to casting but still a possibility
- Do not apply Webril and ace wraps tightly
- Instruct to ice and elevate extremity
- Close follow up if high risk for swelling, ischemia.
- When in doubt, cut it off and look
- Remember pulses lost late.

Pressure sores

Smooth Webril and plaster well

Infection

- Clean, debride and dress all wounds before splint application
- Recheck if significant wound or increasing pain

Any complaints of worsening pain - Take the splint off and look!

